











Mucocele

Pearls

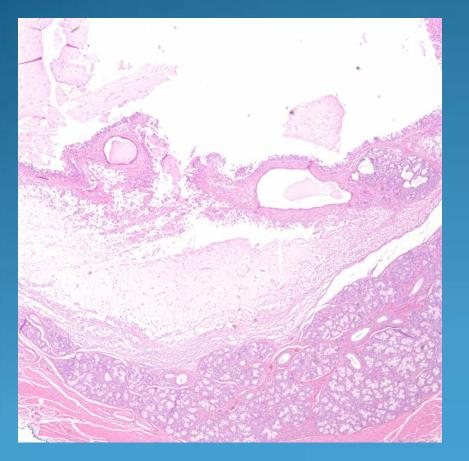

Look for minor salivary glands and squamous mucosa-location is key!
Pseudocyst lined by muciphages
Extravasated mucin in stroma with muciphages